

# OPEN BITE AND FUNCTIONAL REHABILITATION

Dr. Ottavio Fedele



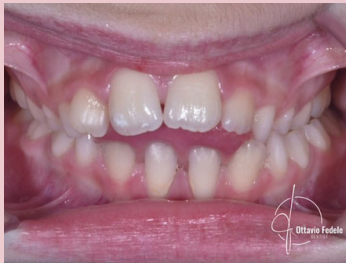

THE PATIENT FIRST VISITED THE CLINIC WITH MALOCCLUSION, AN OPEN BITE, AND TARTAR BUILDUP ON THE LOWER INCISORS.

IN JUST 2 MONTHS, SIGNIFICANT PROGRESS HAS BEEN MADE IN REHABILITATING THE SWALLOWING FUNCTION AND TONGUE POSTURE OF CAMILLA, AN 8-YEAR-OLD PATIENT.

T0 - START OF TREATMENT



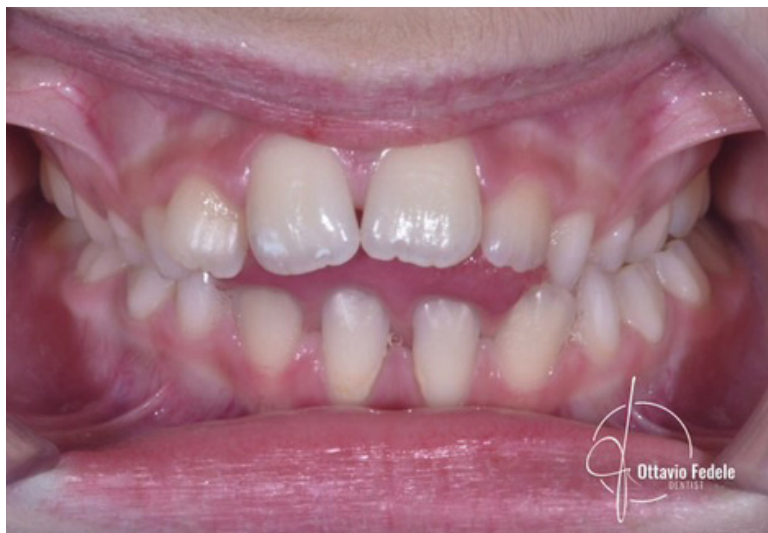

T1 - AFTER 2 MONTHS OF TREATMENT



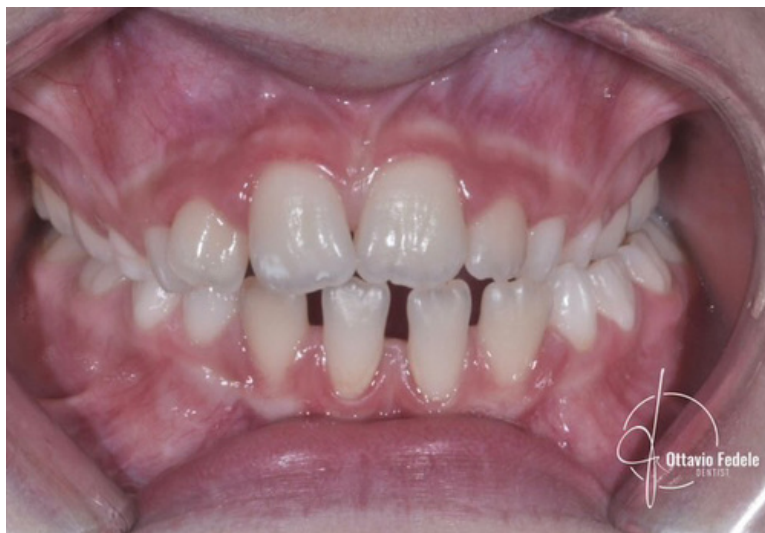

FROGGY MOUTH